Flash Cards Venus Blood Drainage

Chapter 6

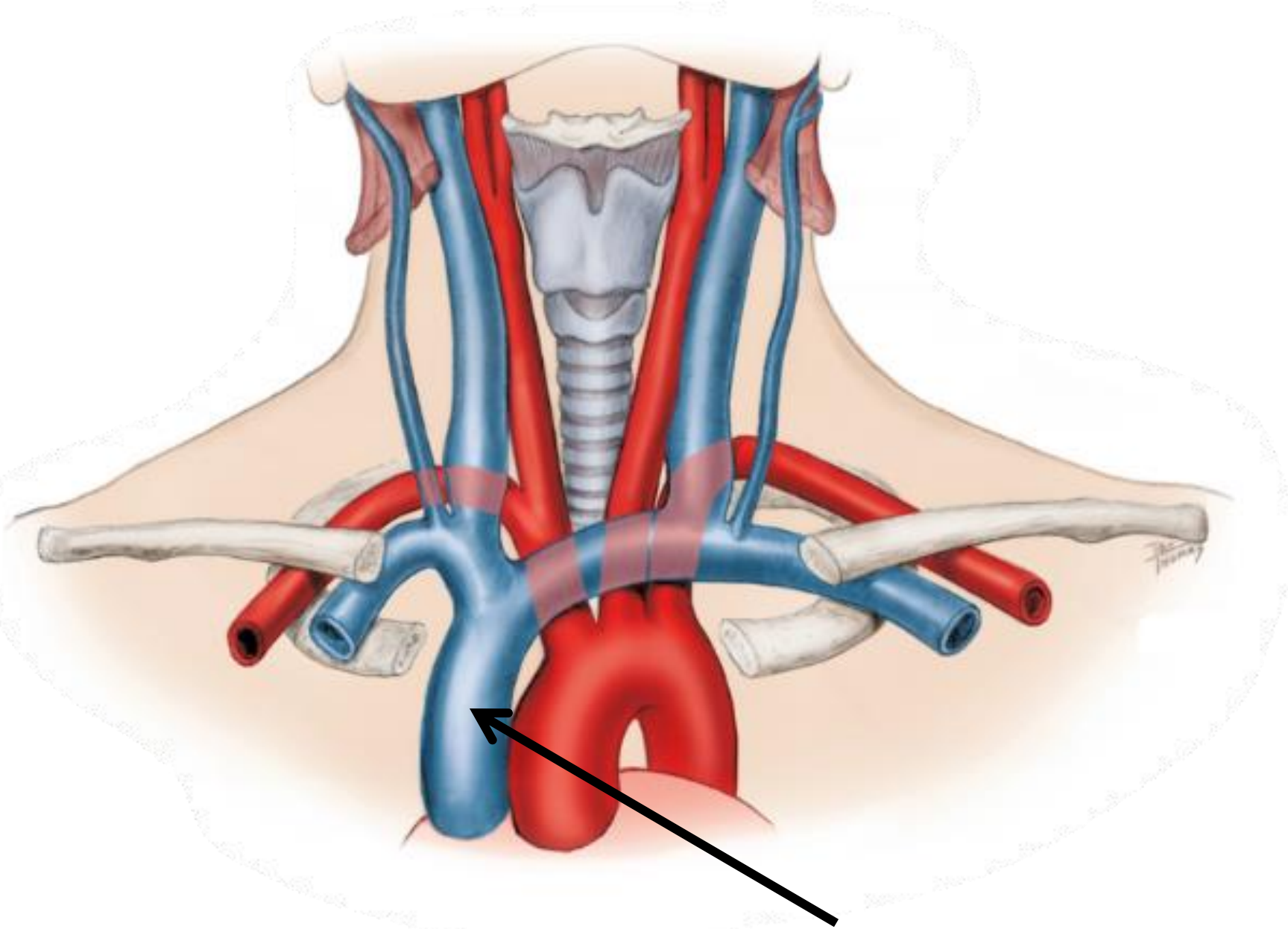

Superior Vena Cava
-Into the right atria of the heart

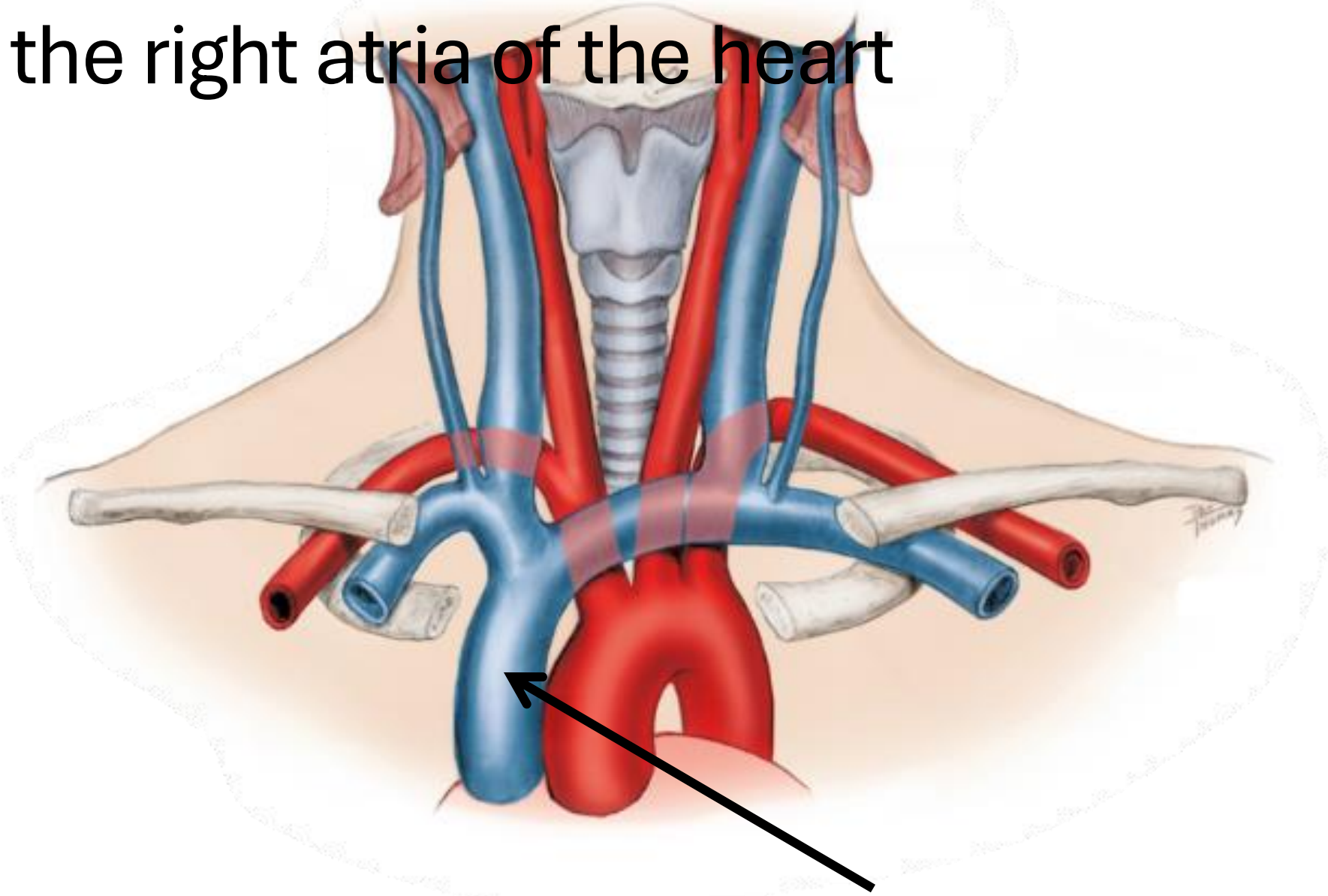

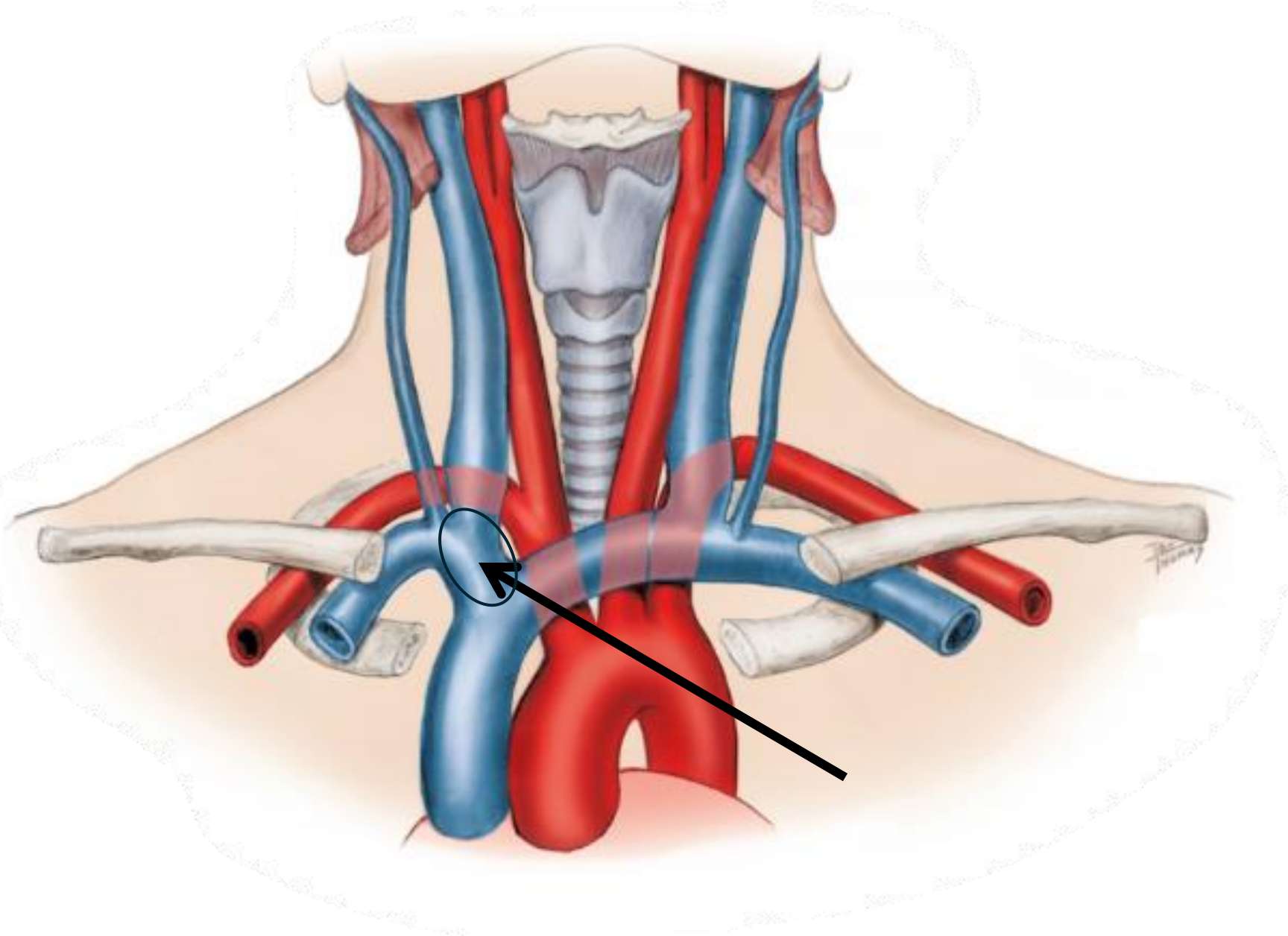

Right Brachiocephalic Vein

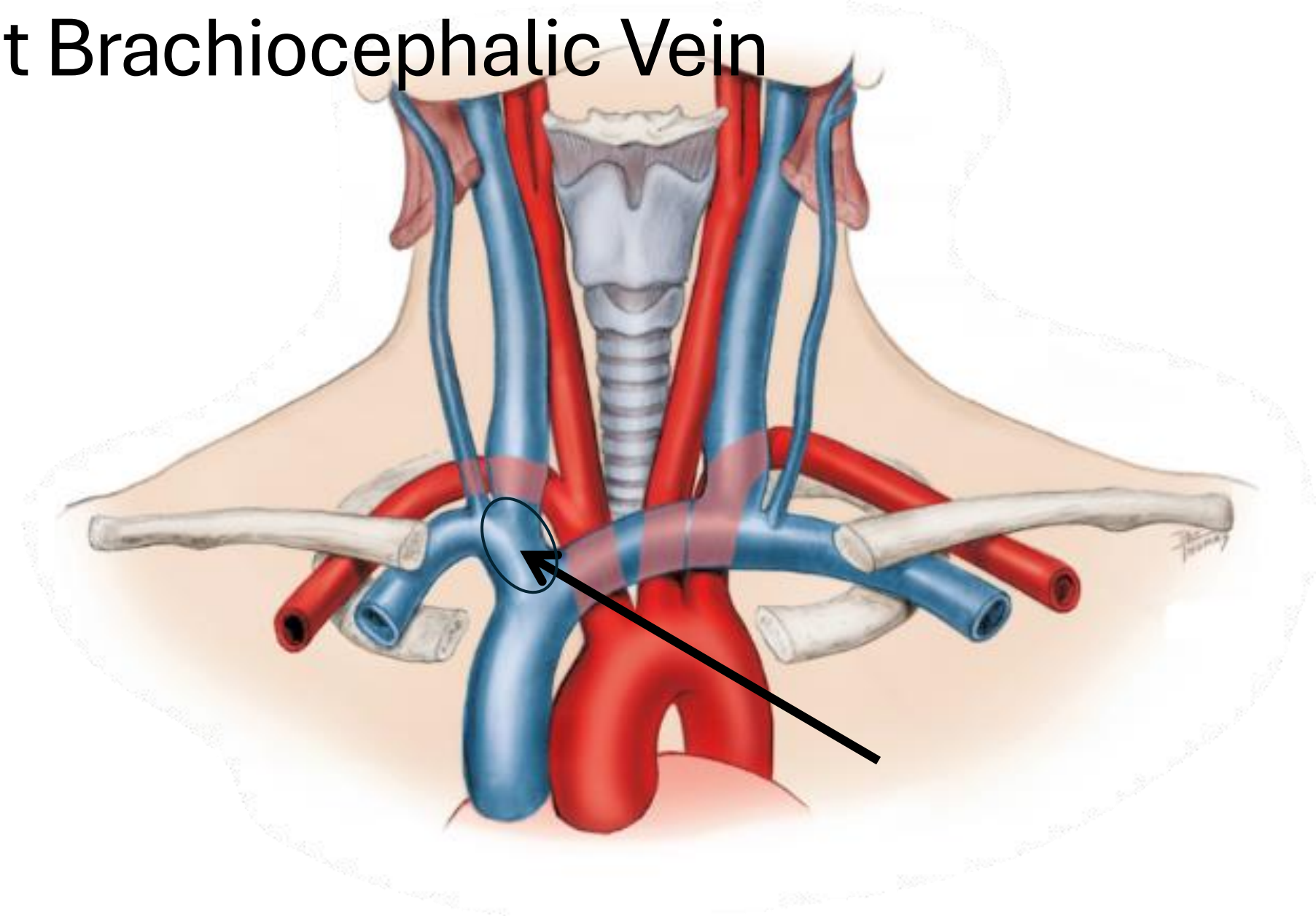

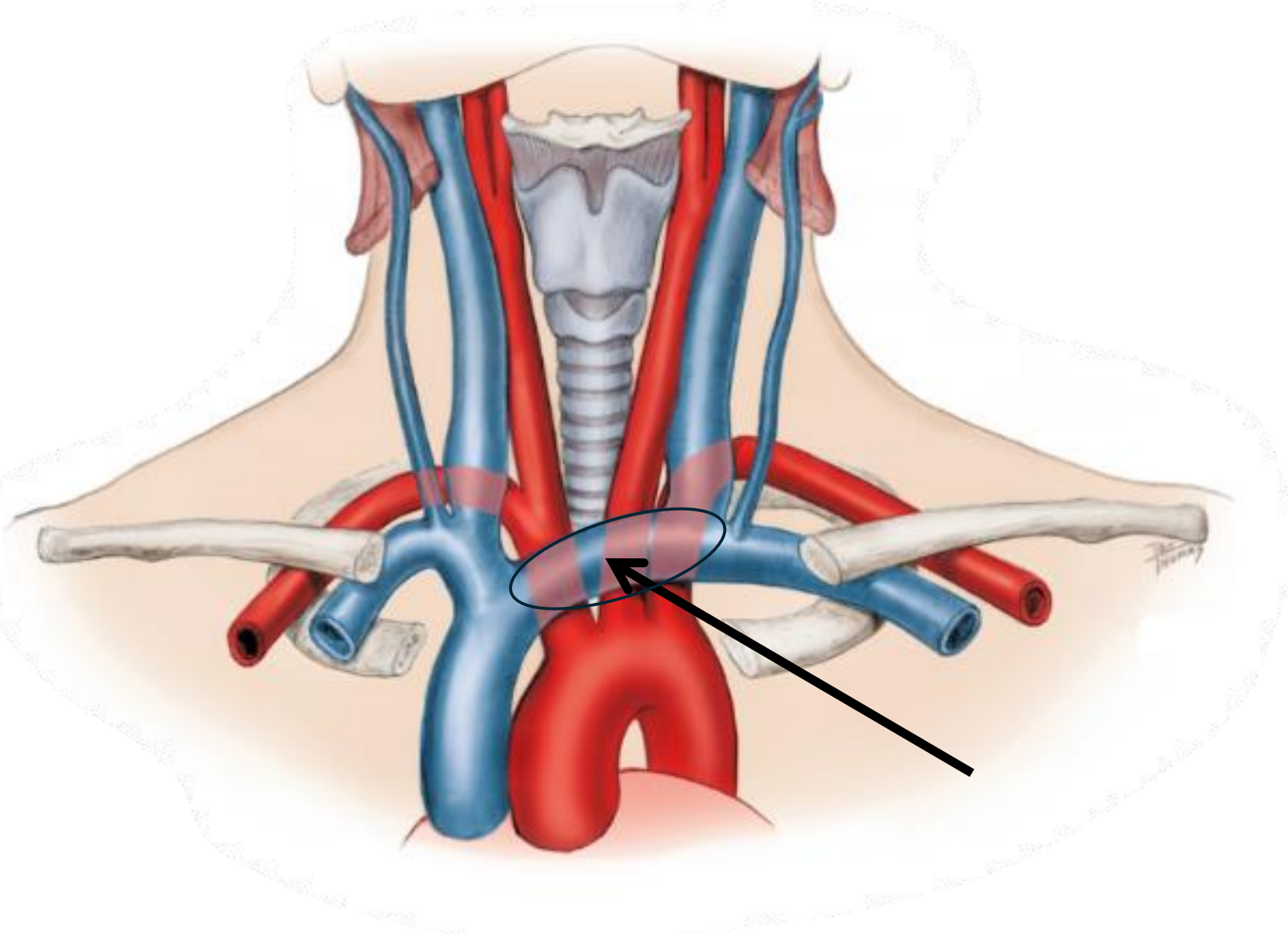

Left Brachiocephalic Vein

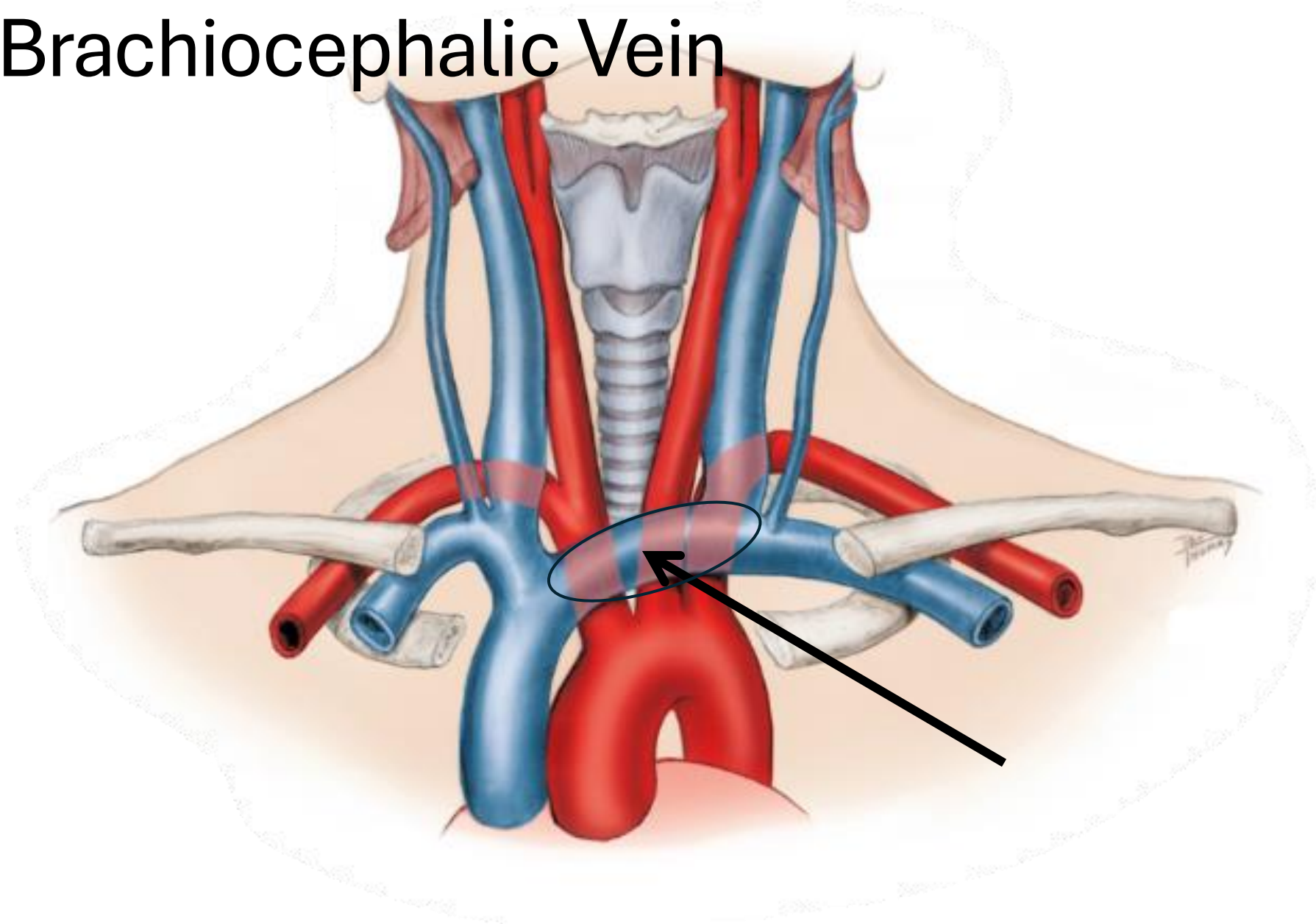

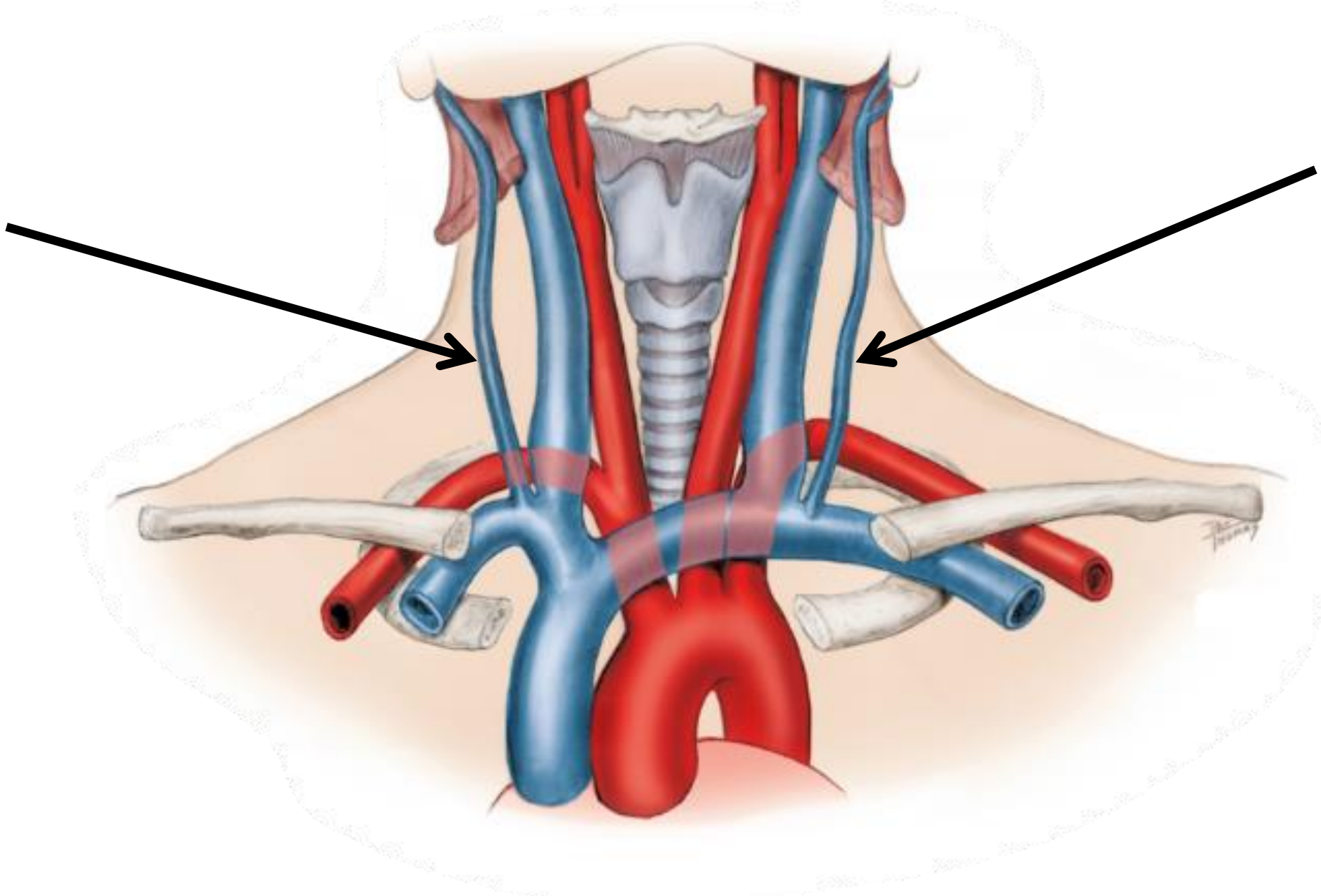

Right and Left External Jugular Veins

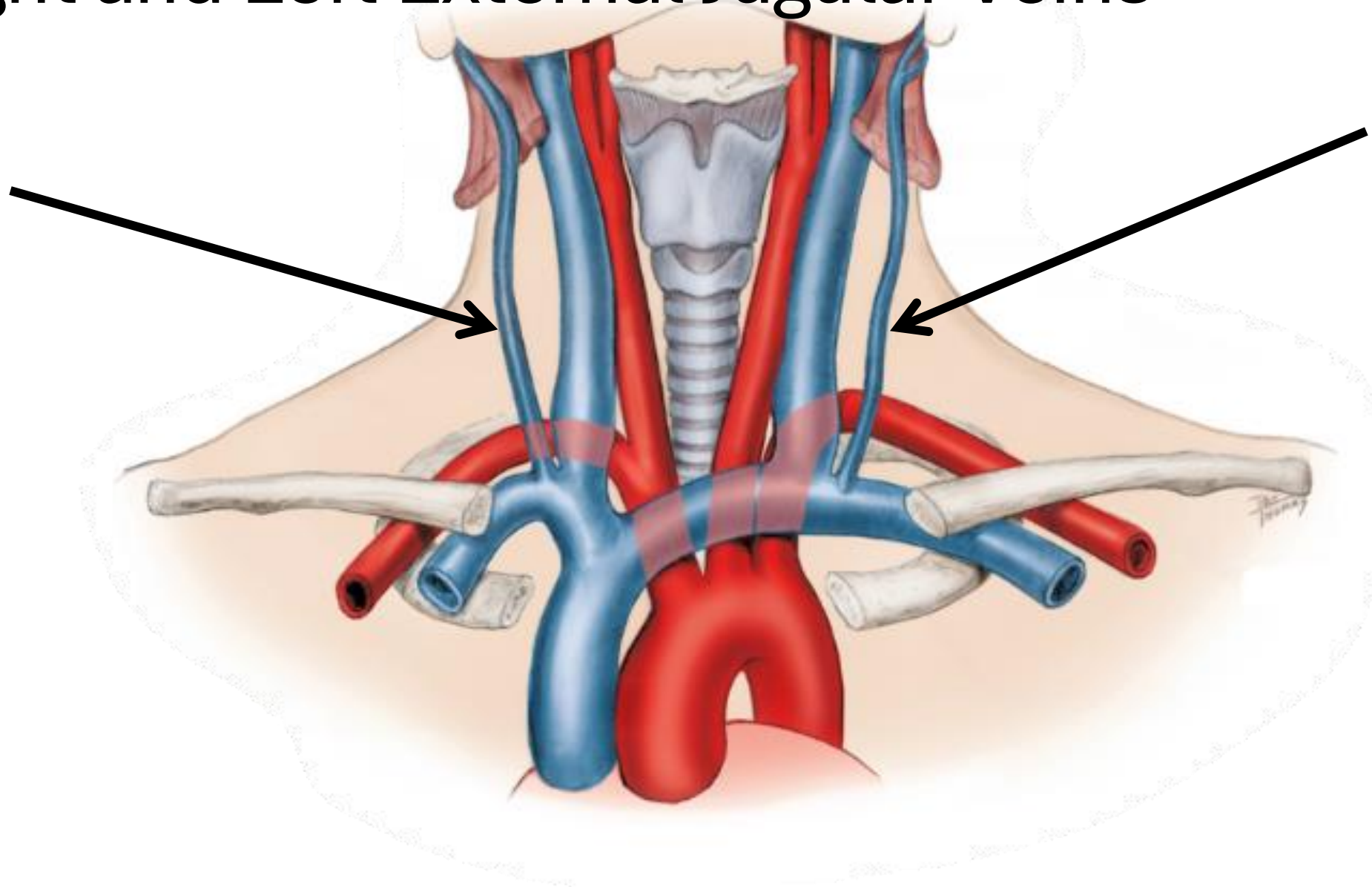

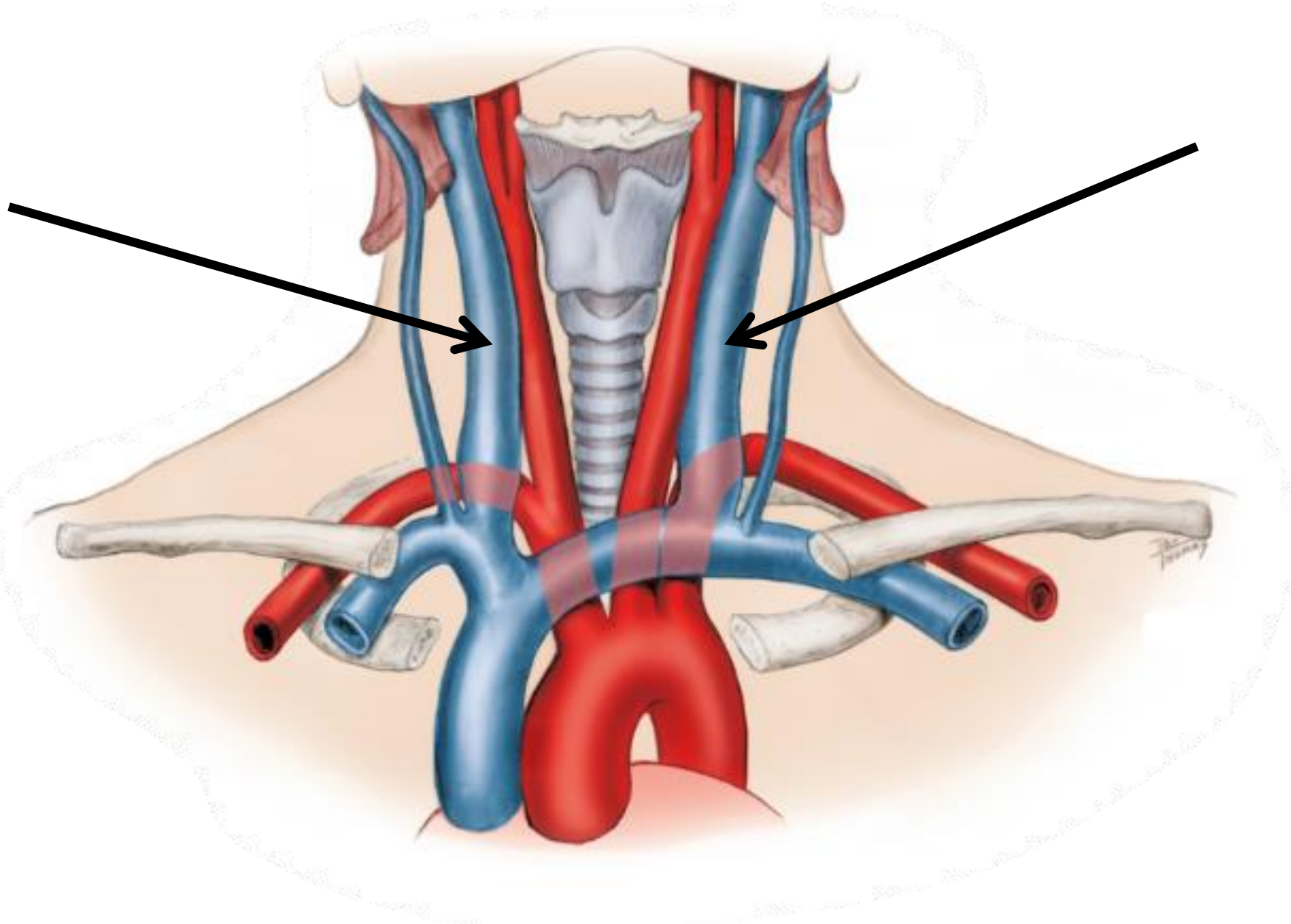

Right and Left Internal Jugular Veins

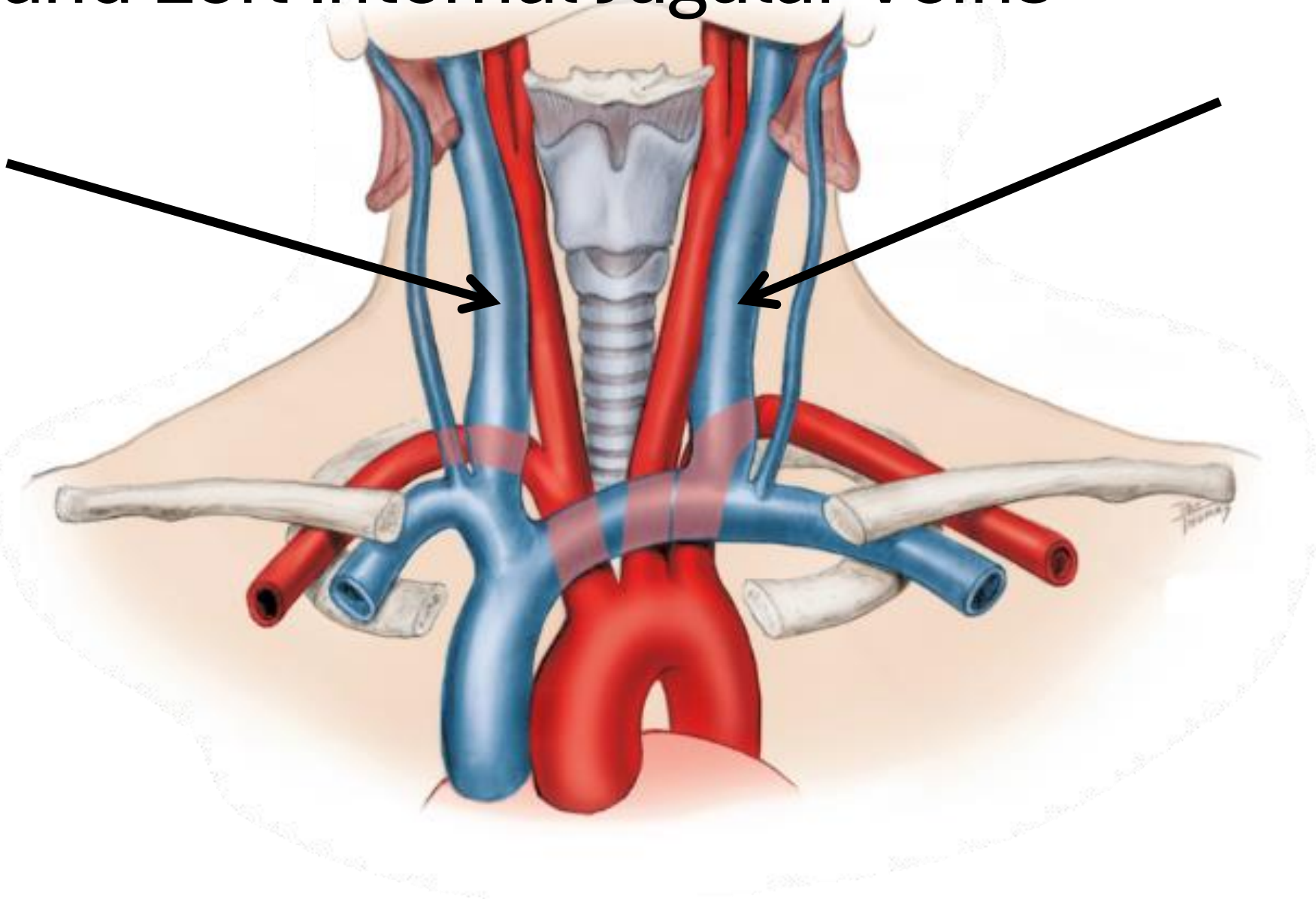

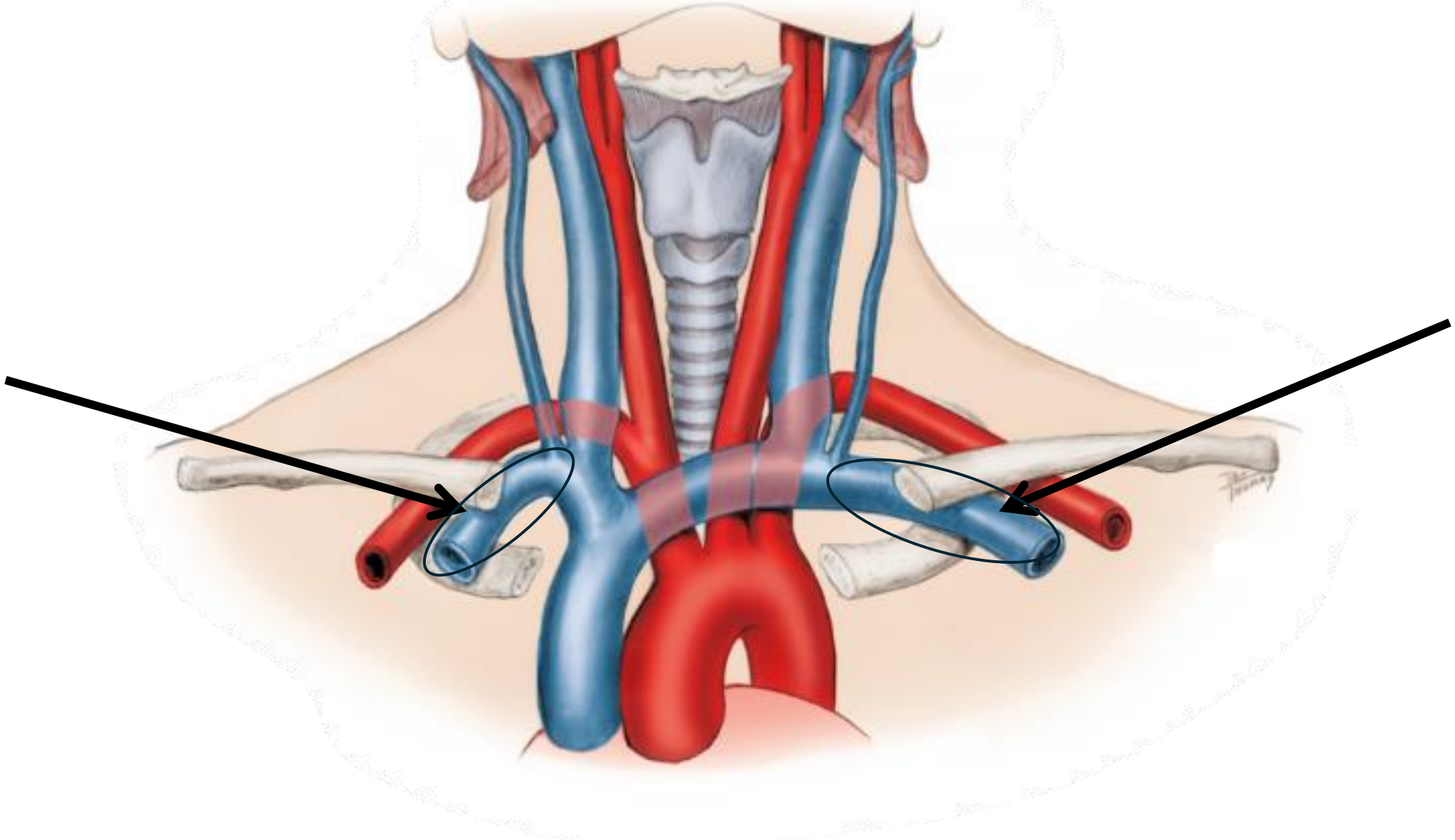

Right and Left Subclavian Veins

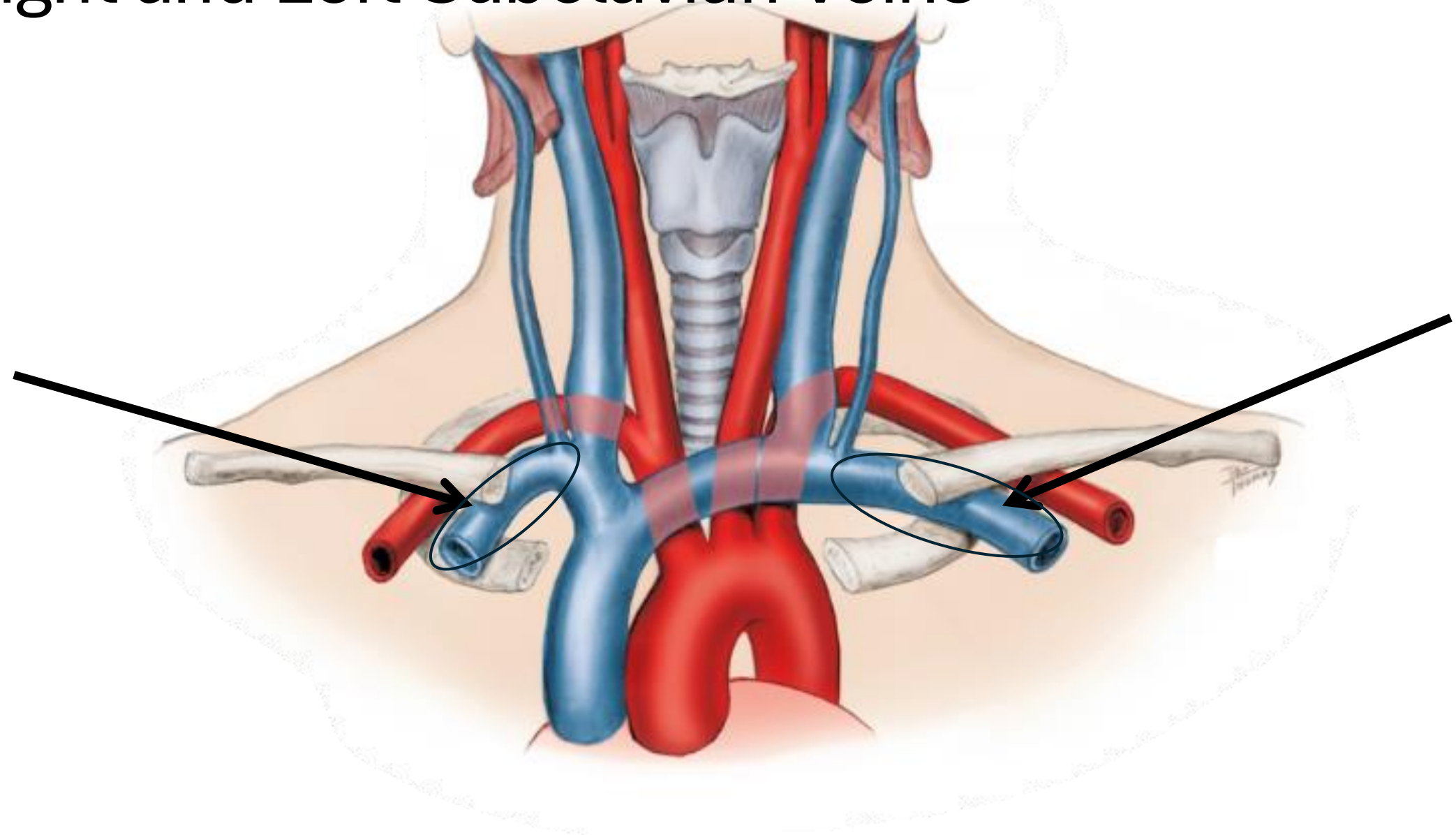

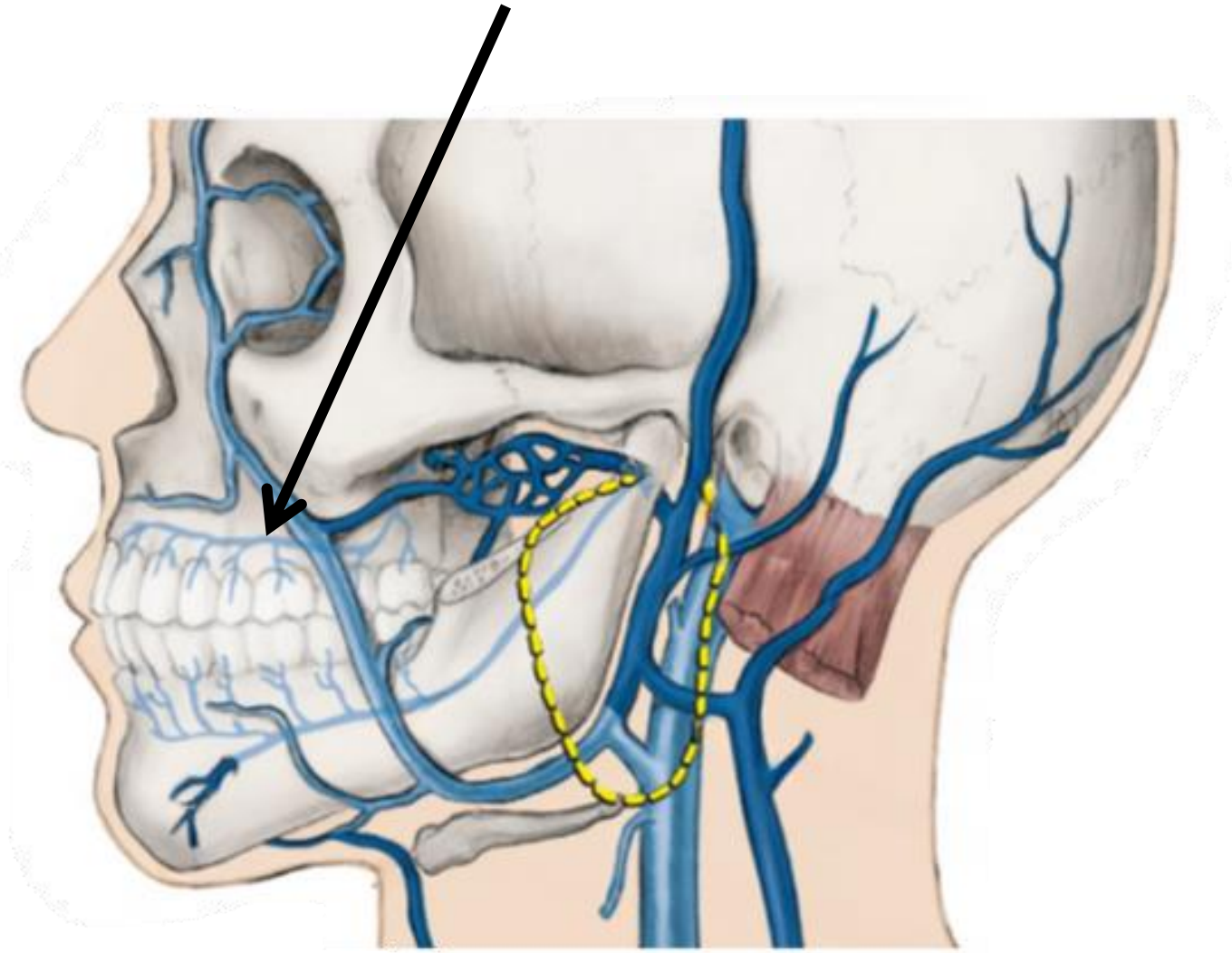

Posterior Superior Alveolar Vein

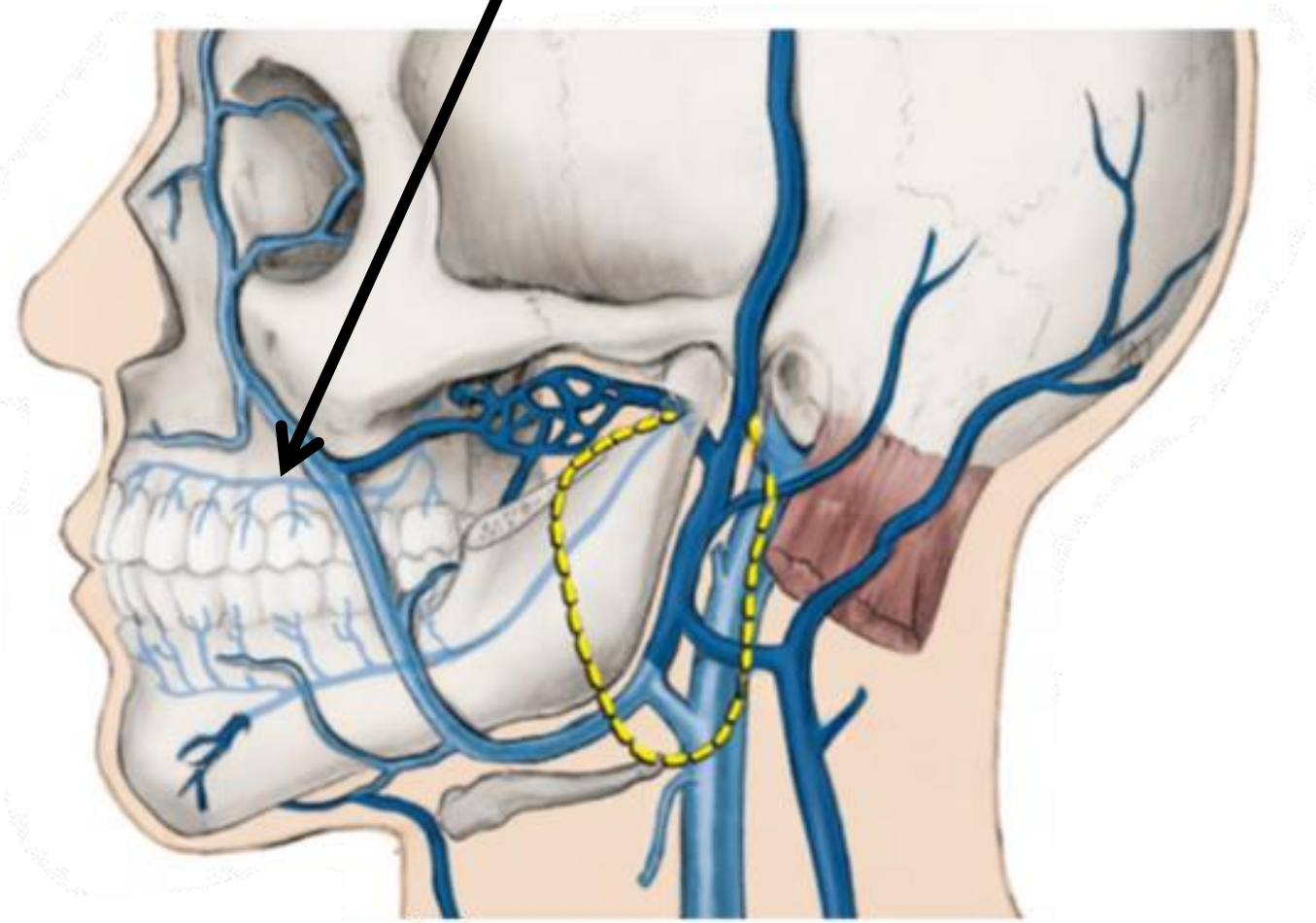

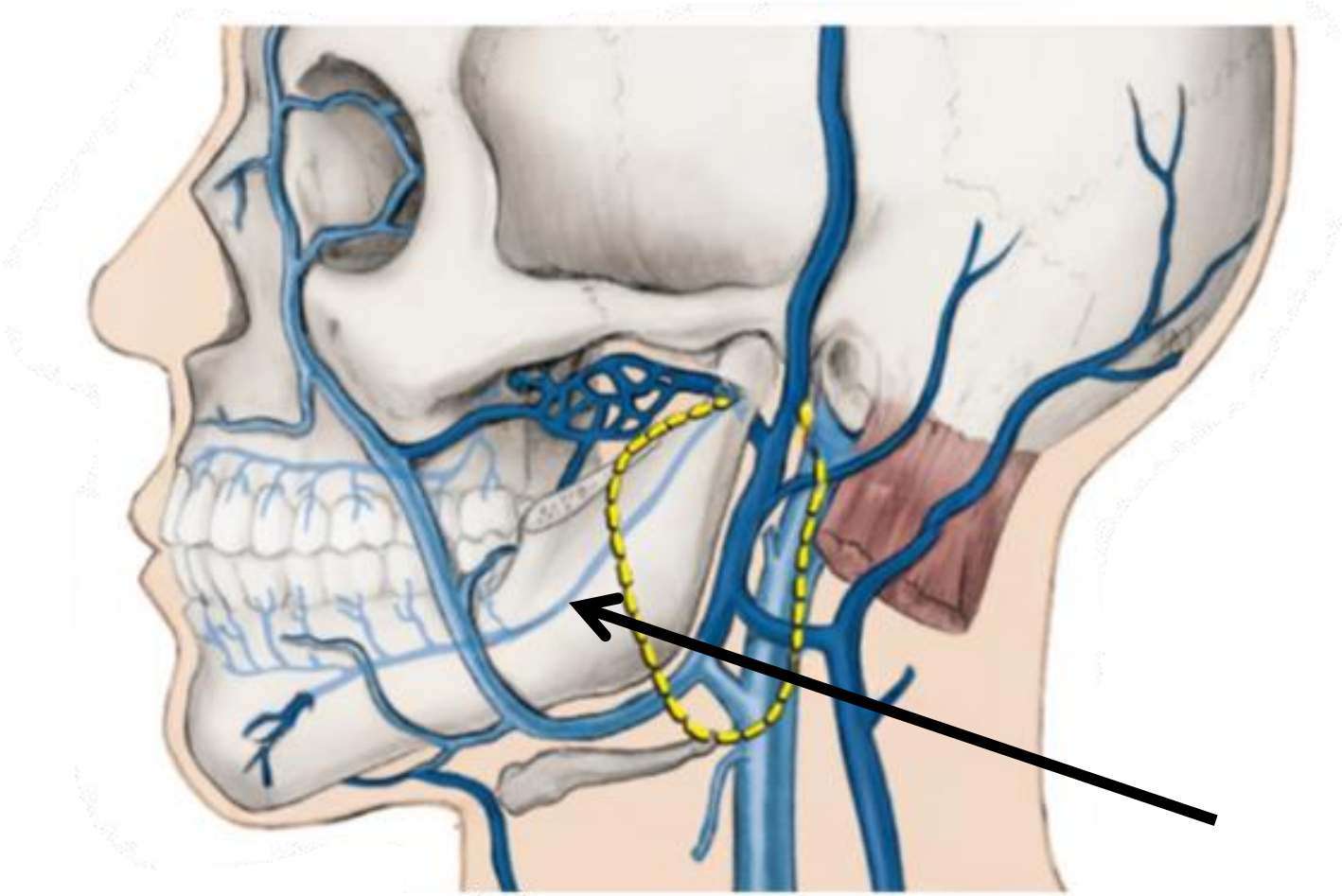

Inferior Alveolar Vein

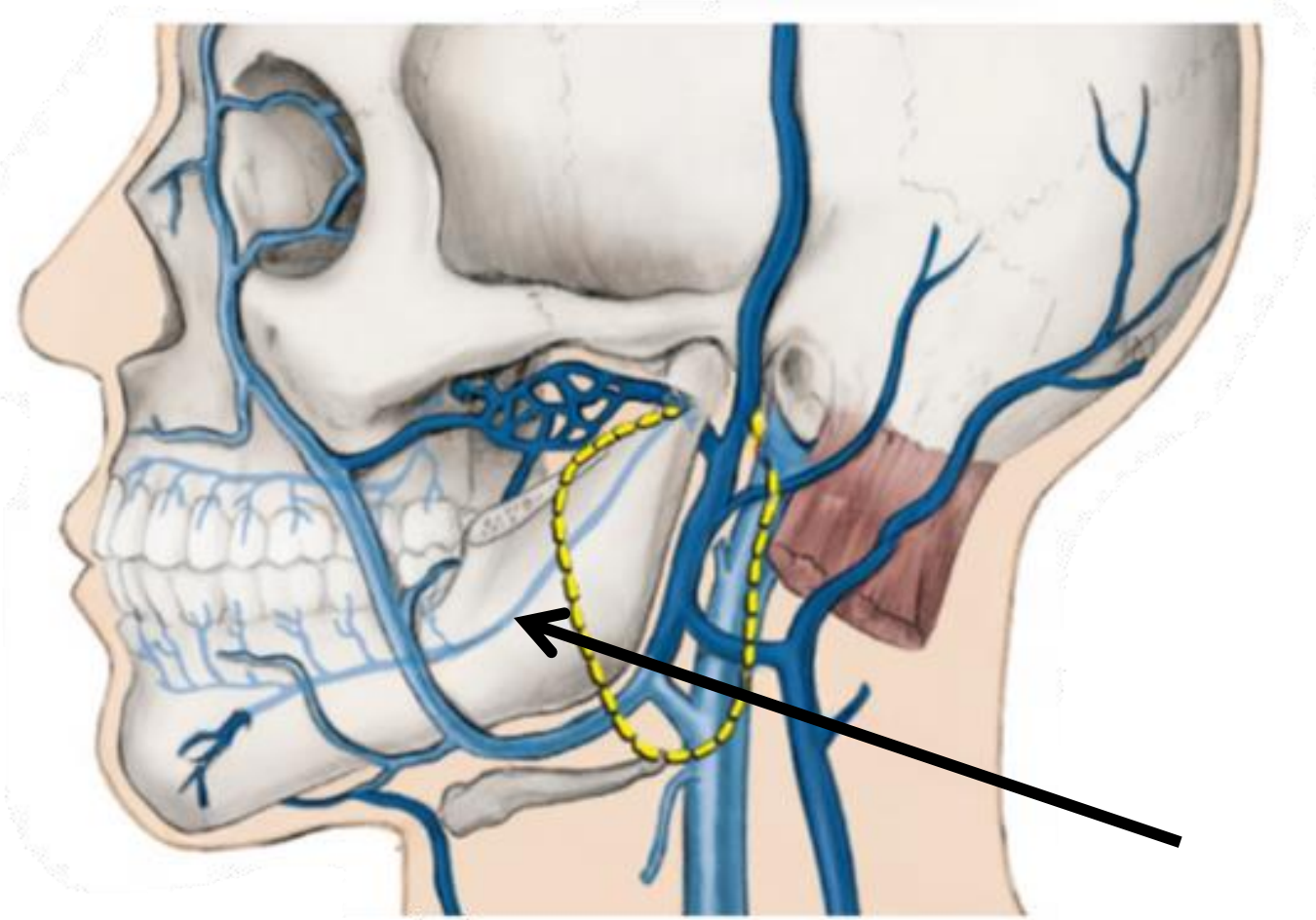

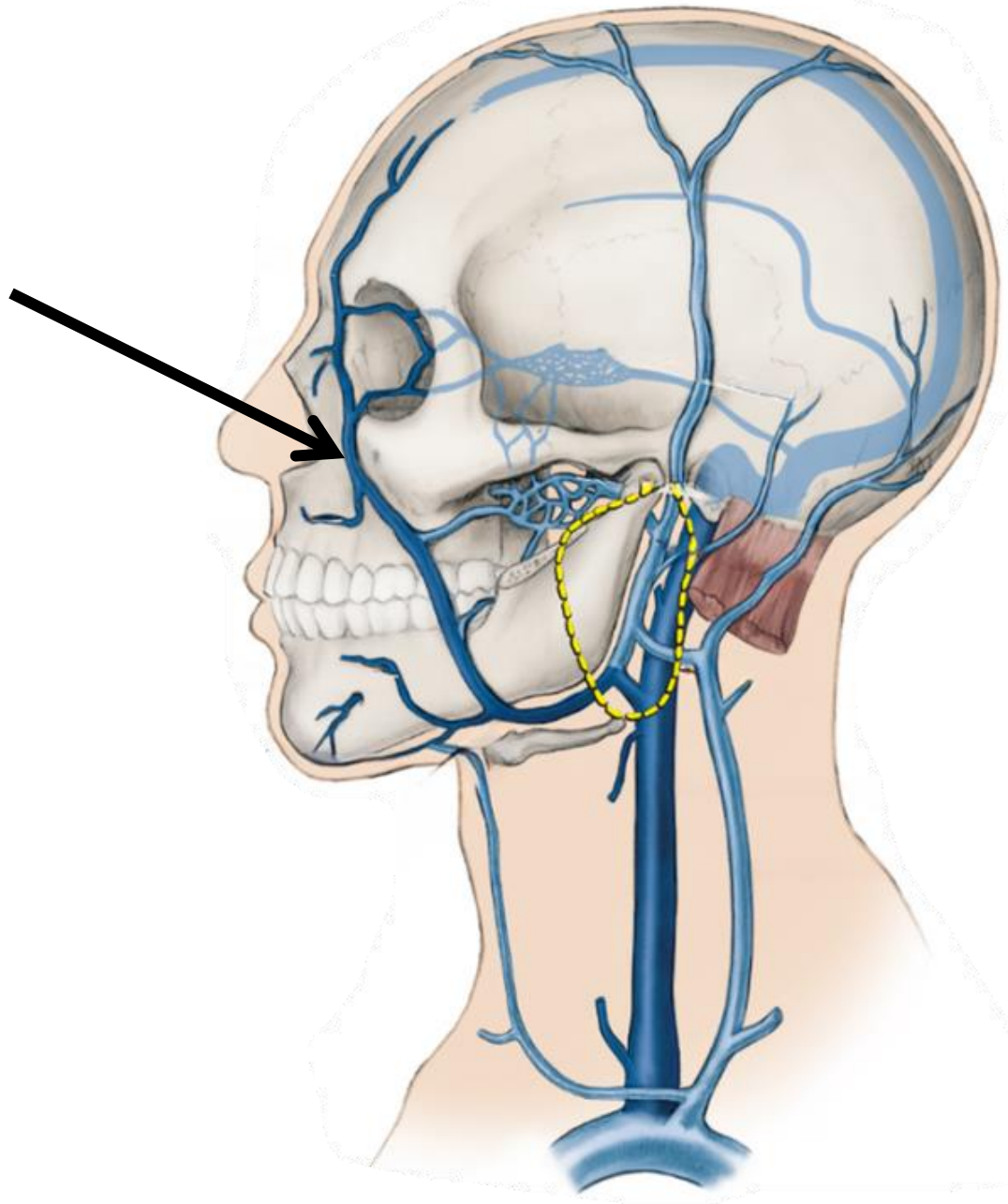

Facial Vein

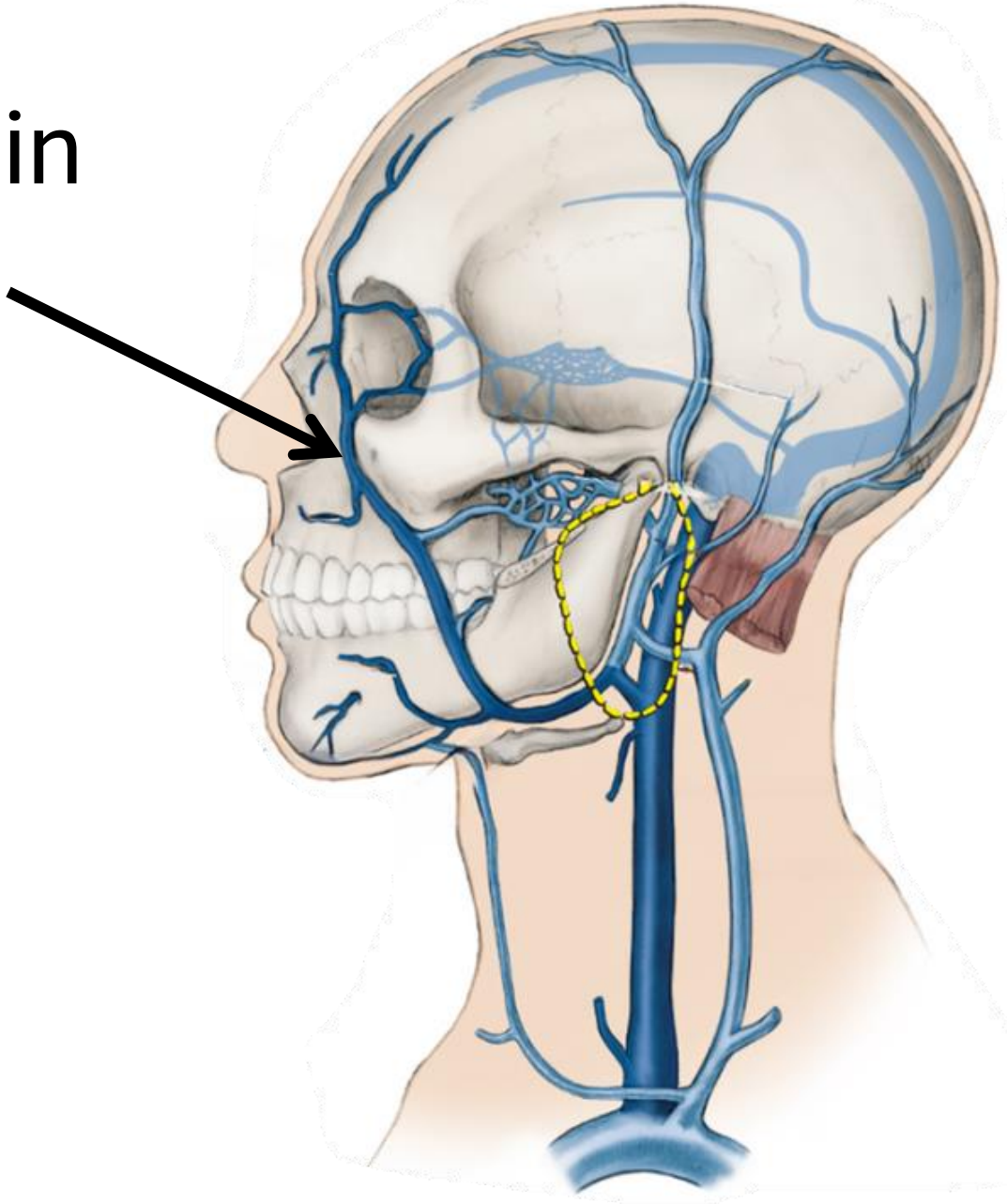

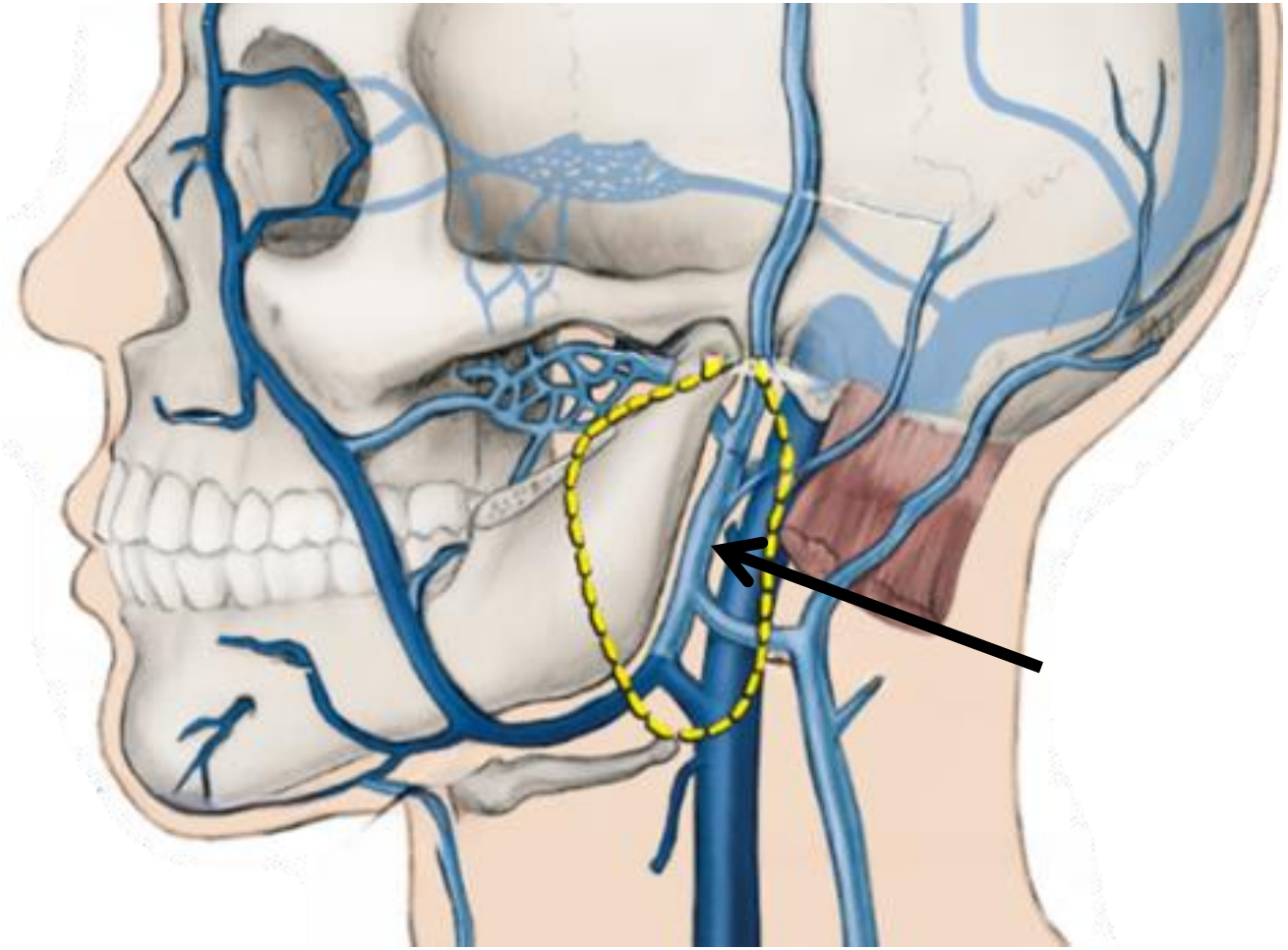

Retromandibular Vein

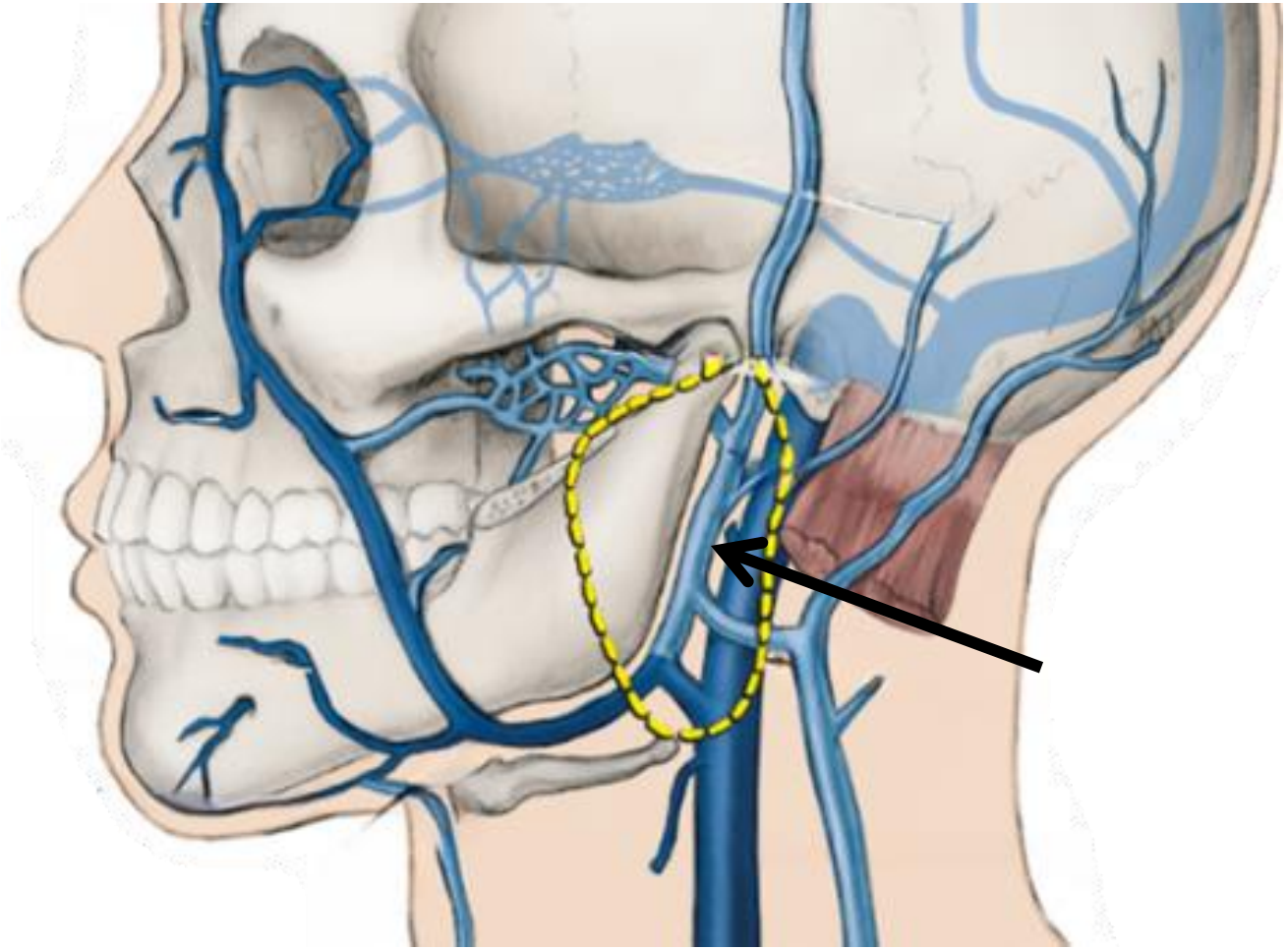

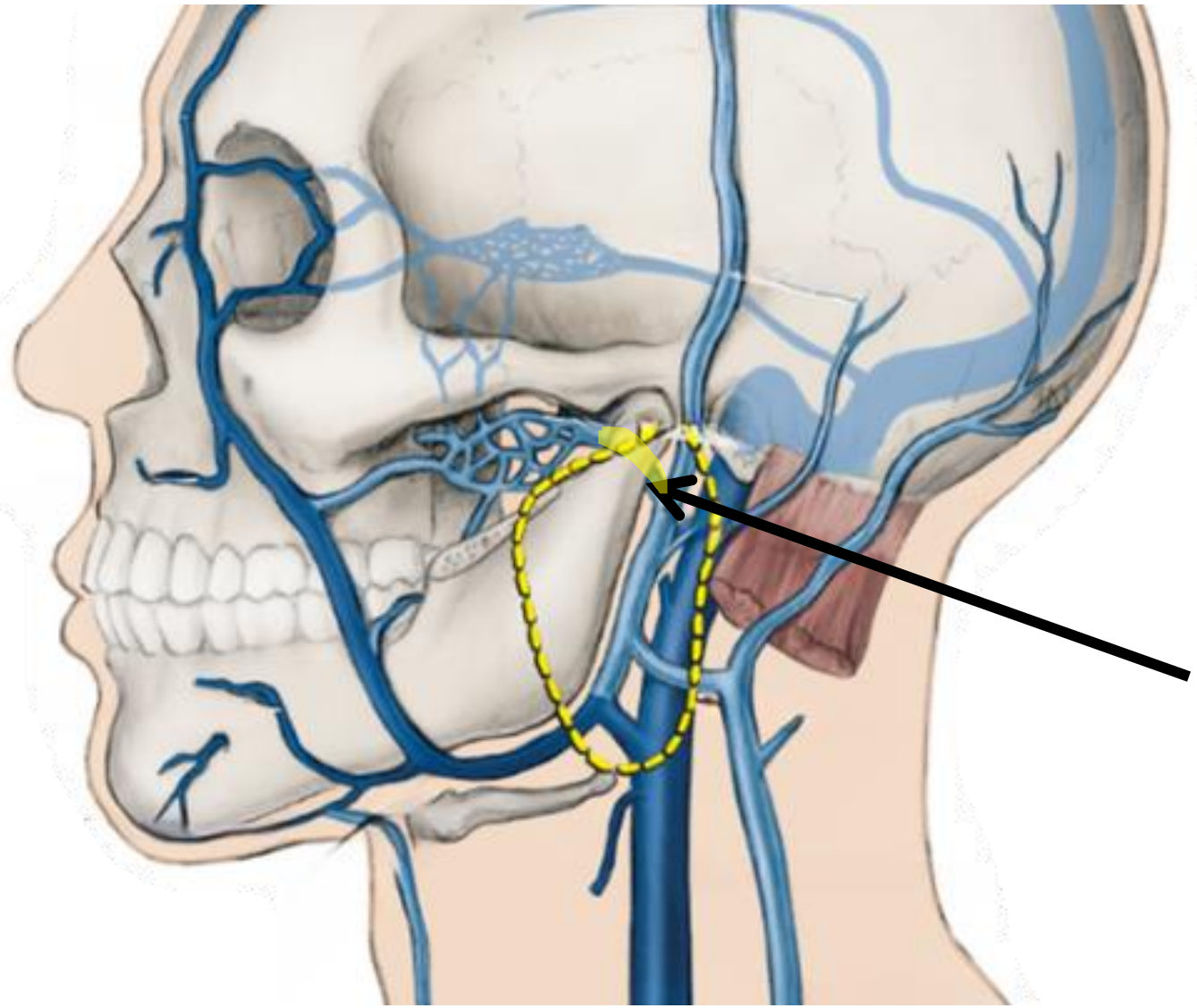

Maxillary Vein

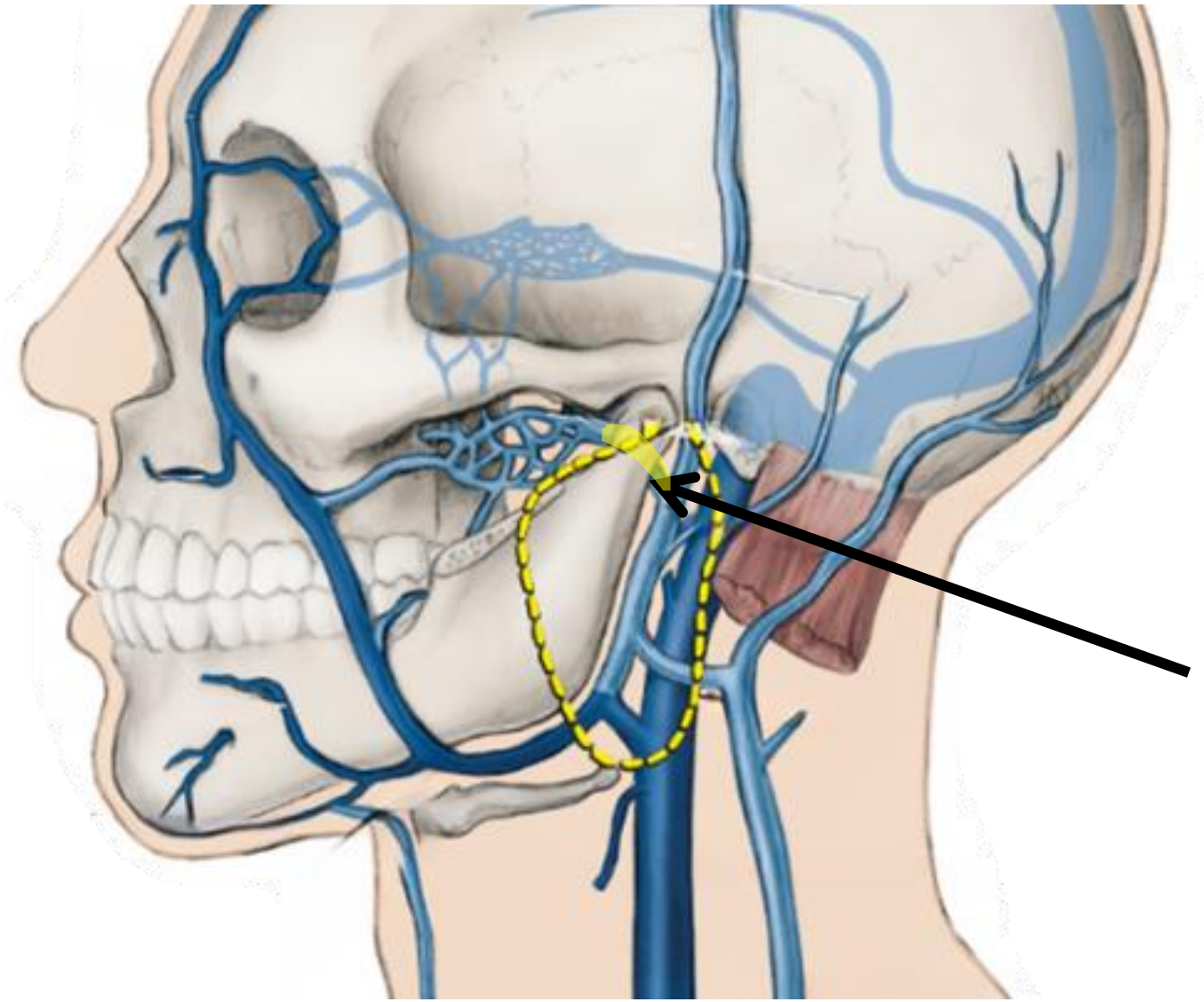

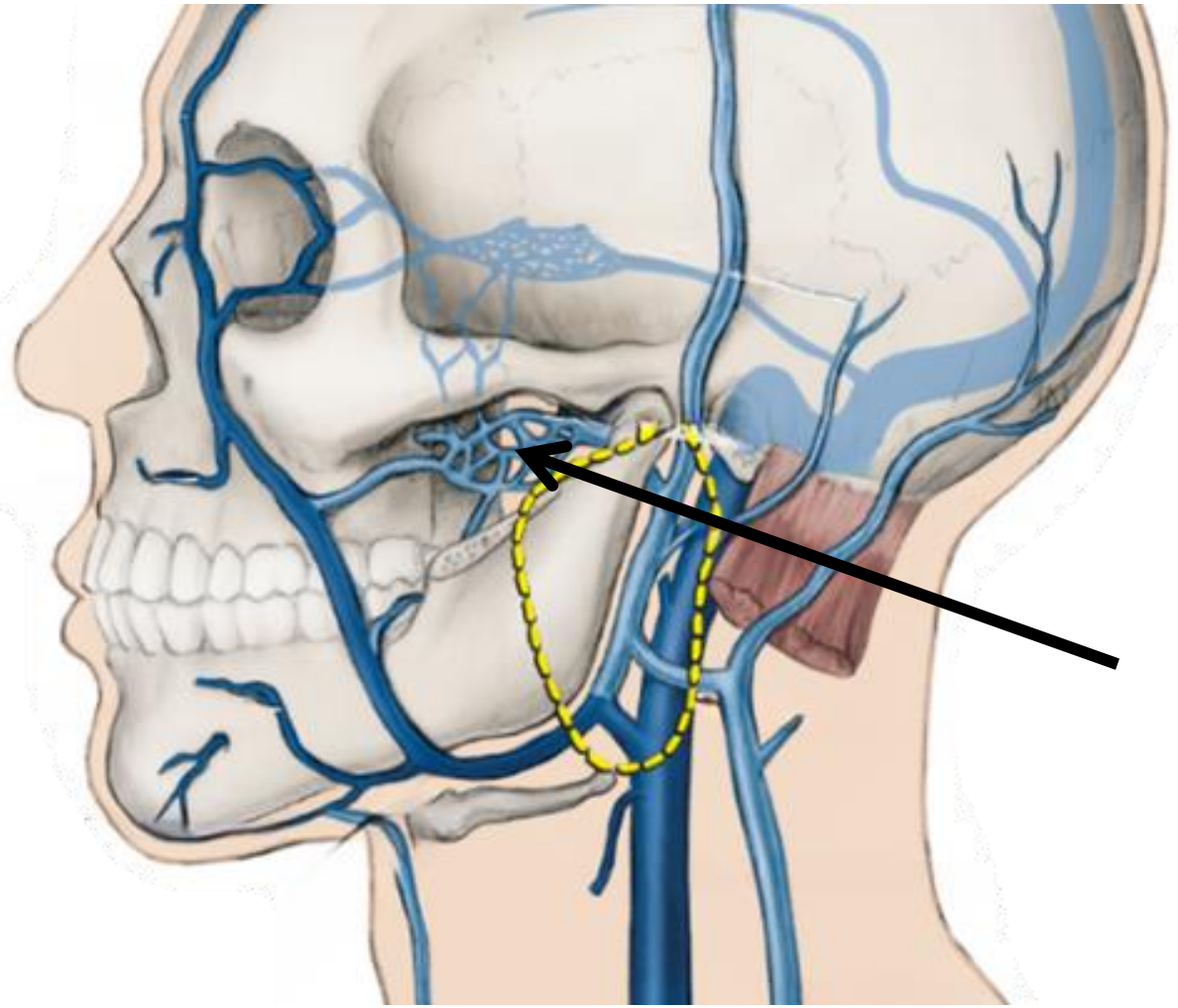

Pterygoid Plexus of Veins

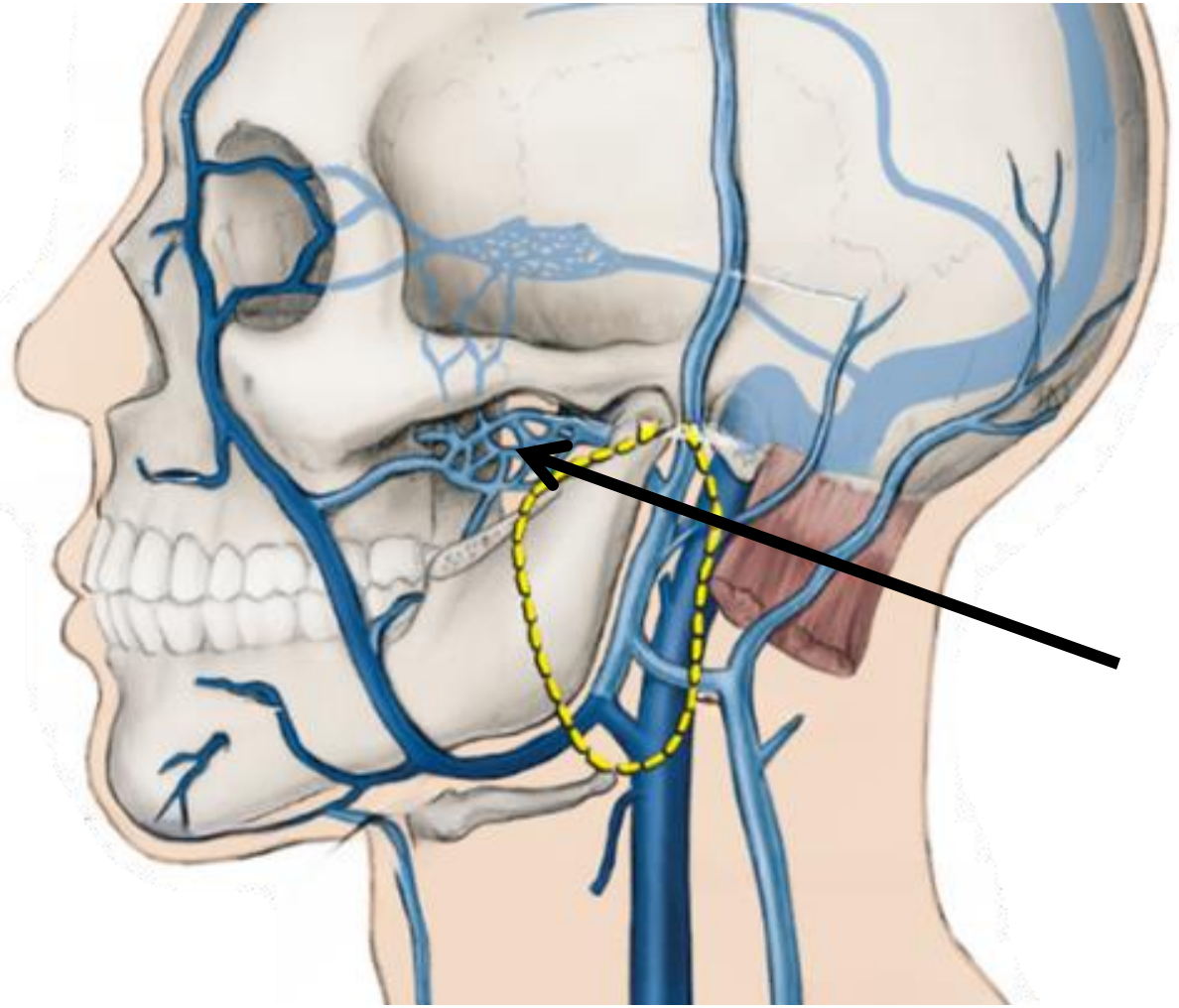

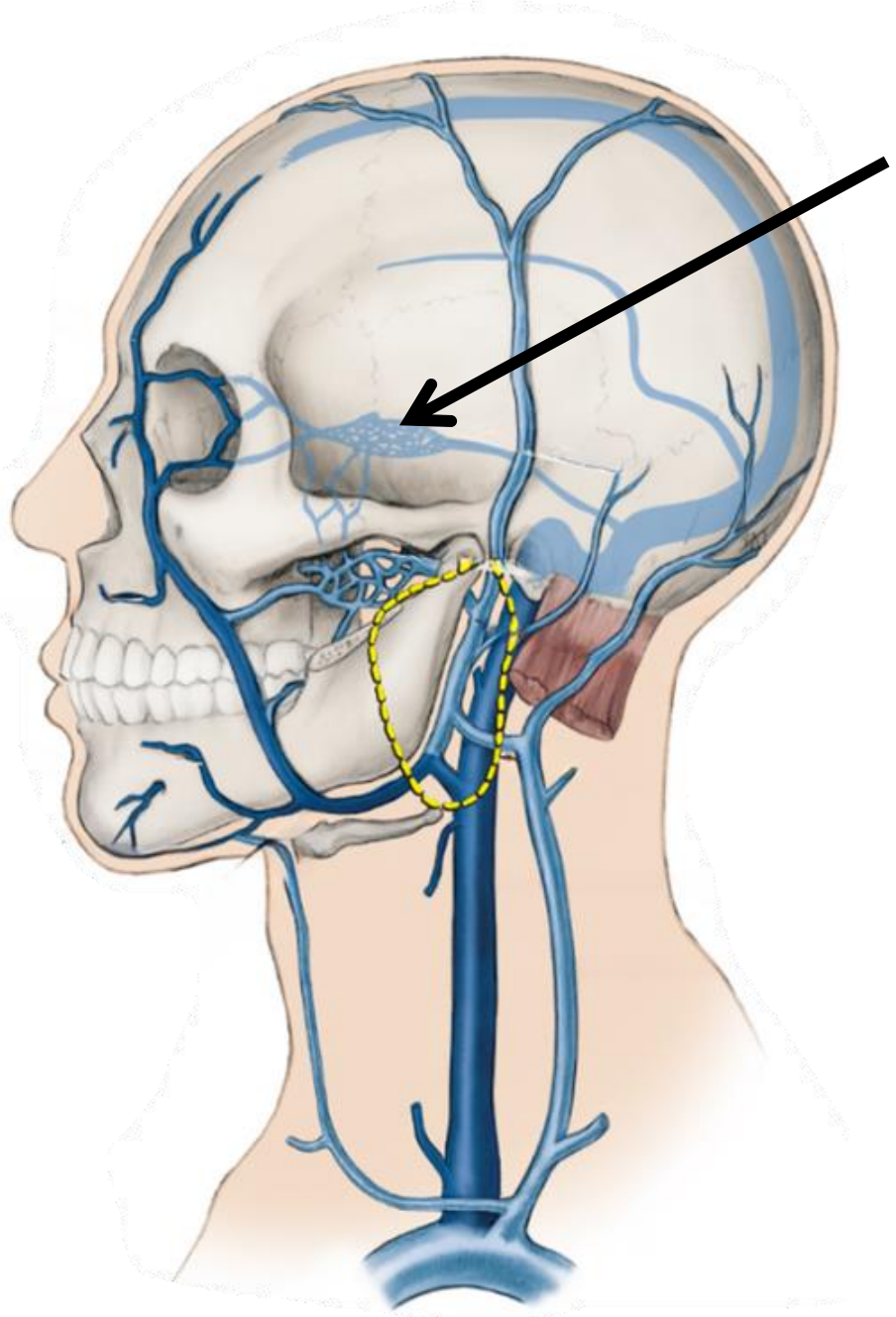
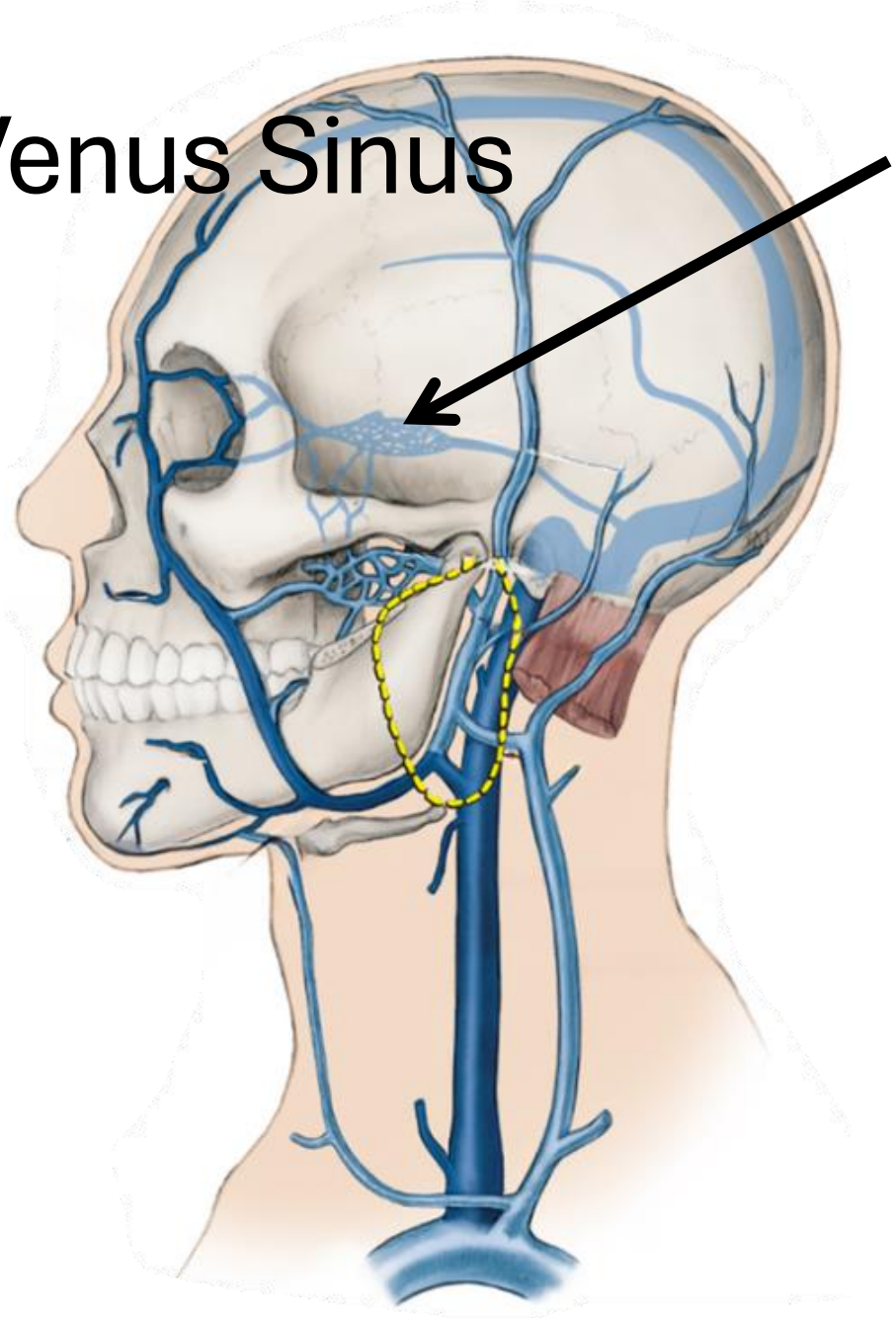
Cavernous Venus Sinus